# RFA後出血

- 67F
- HCV(+))にて受診中
  - 2008/01/21 CTにて  
S4,8病変
  - 02/29 CTA・CTAPに  
て抜け像

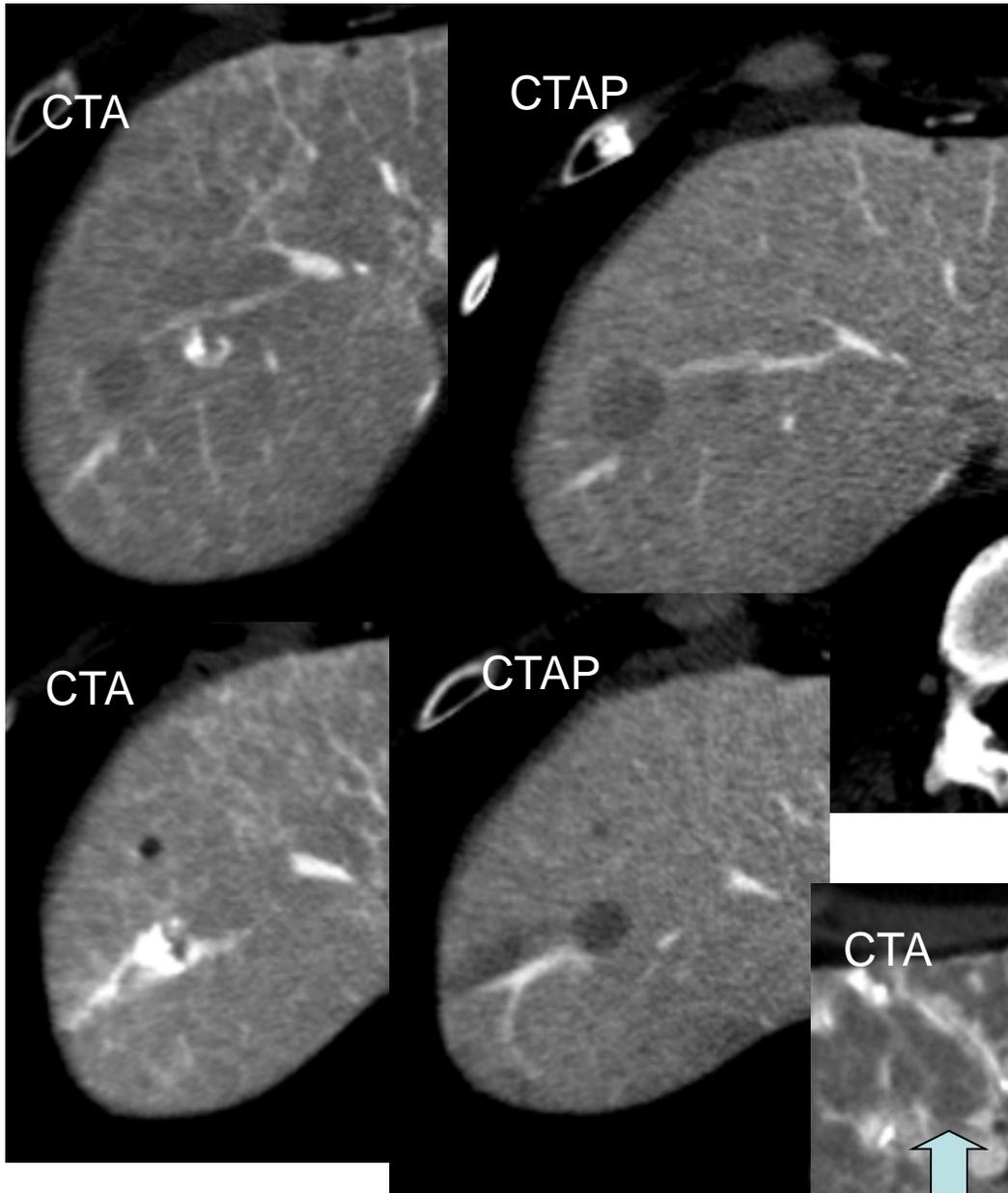

2008/02/29

S4,8 染まらない結節  
S8 血管腫



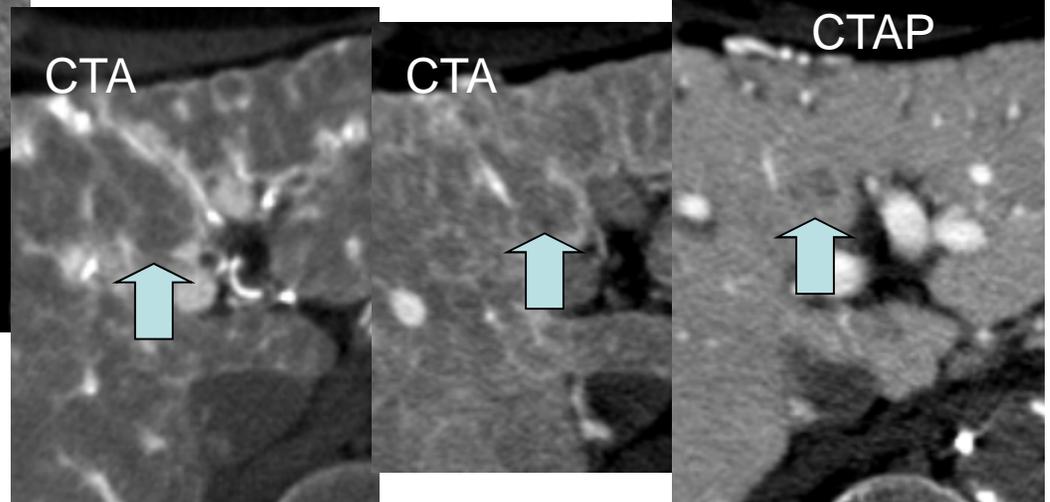

2009/11/10



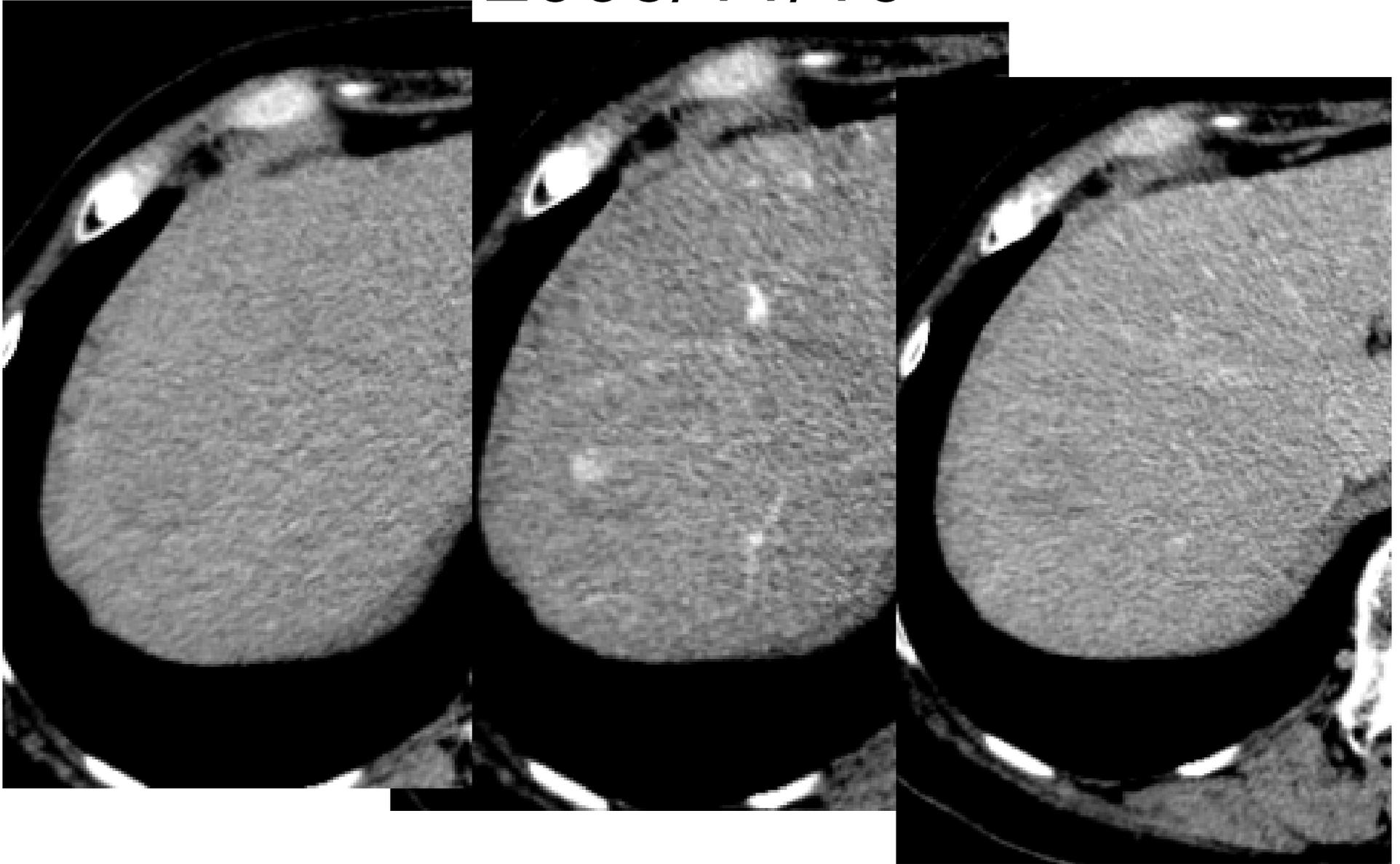

2009/12/21



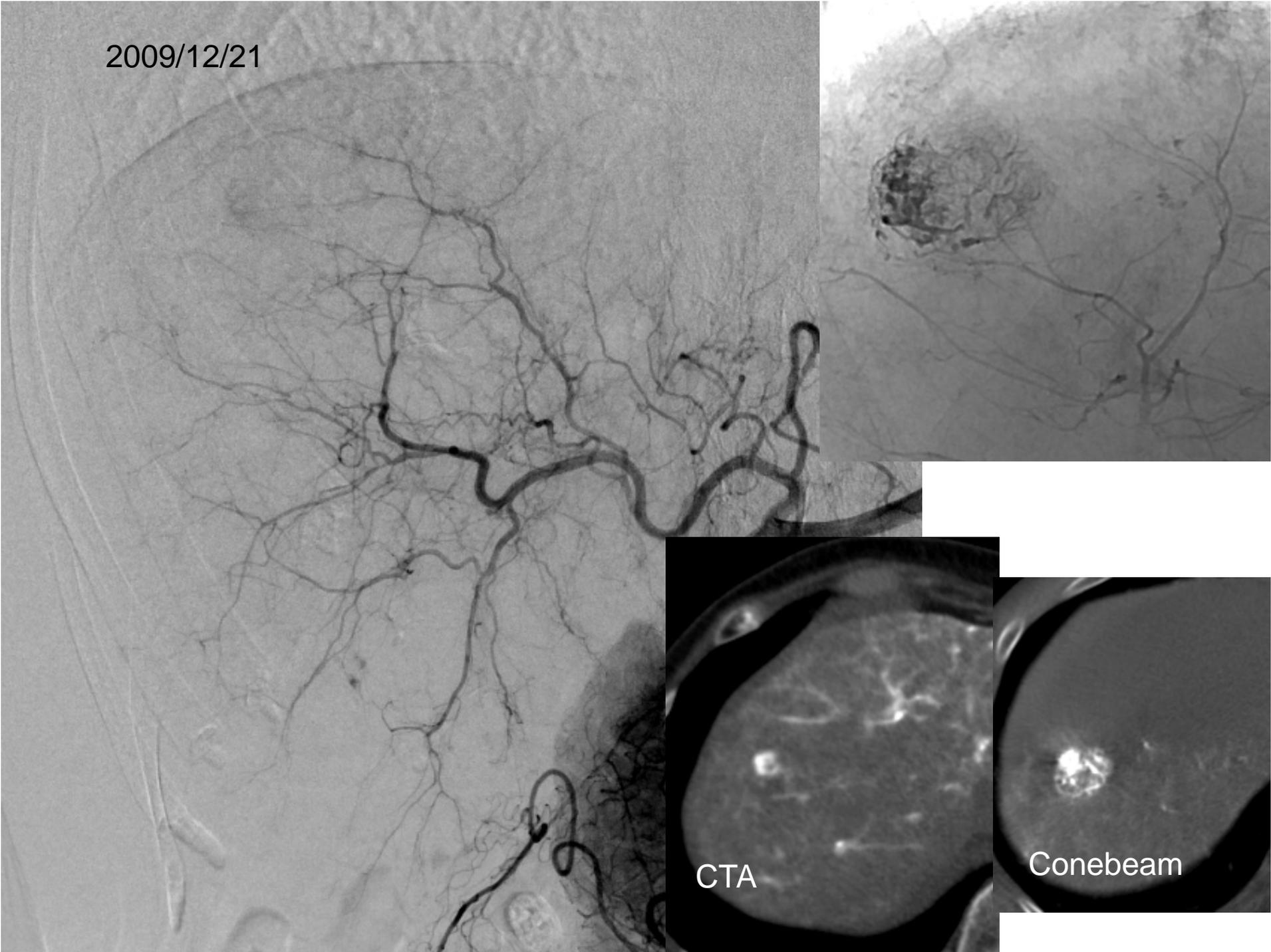

CTA

Conebeam

2010/06/16



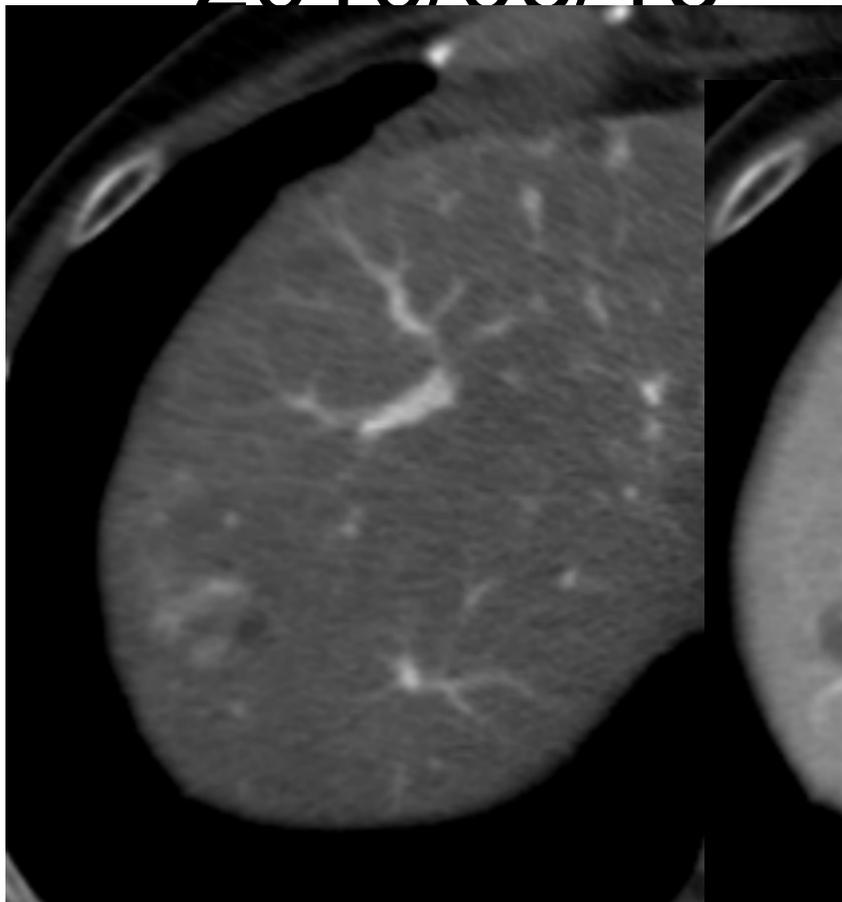

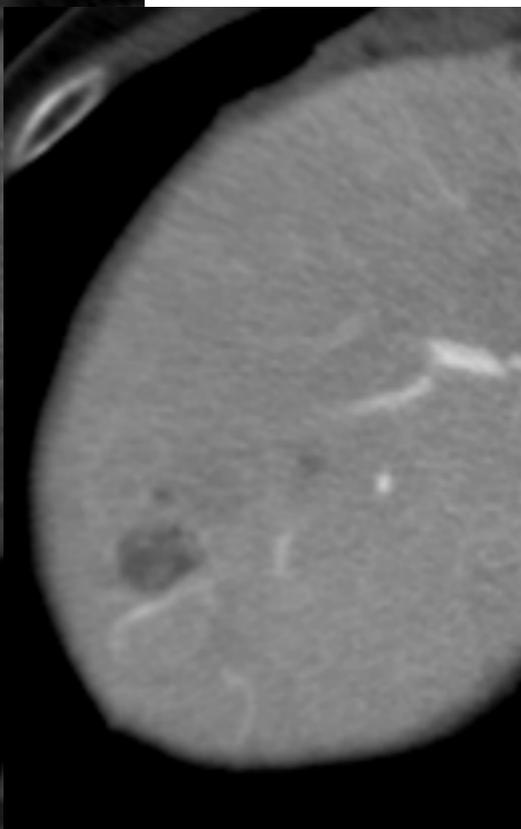

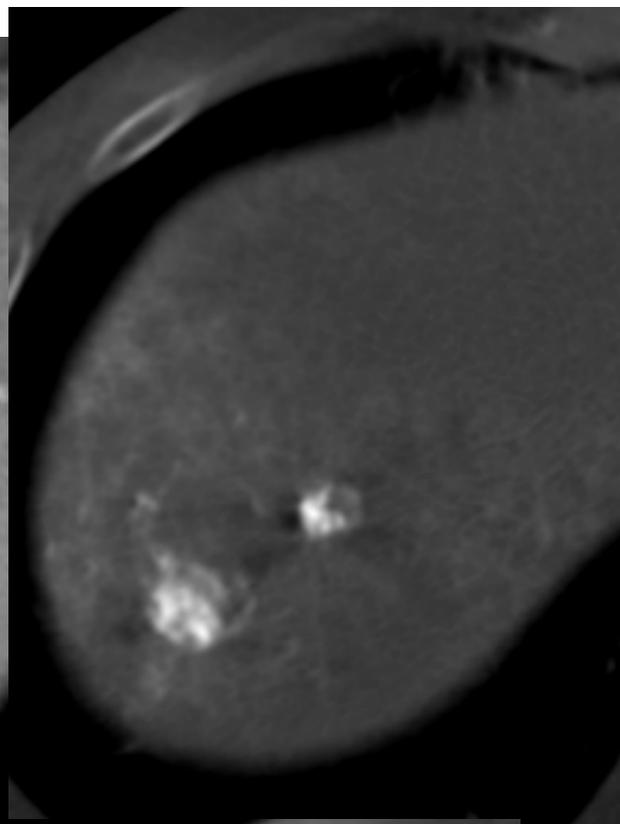

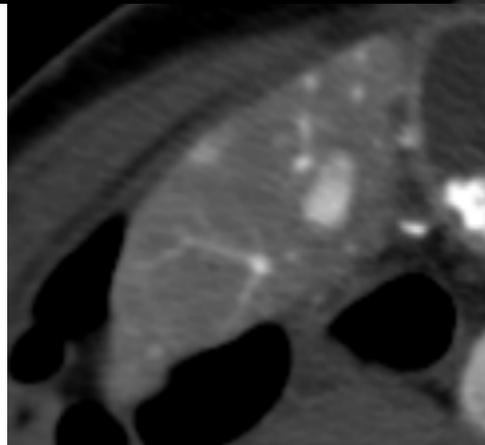

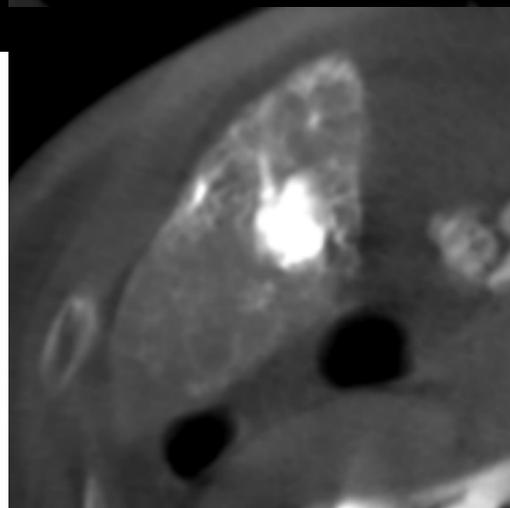

2011/02/23



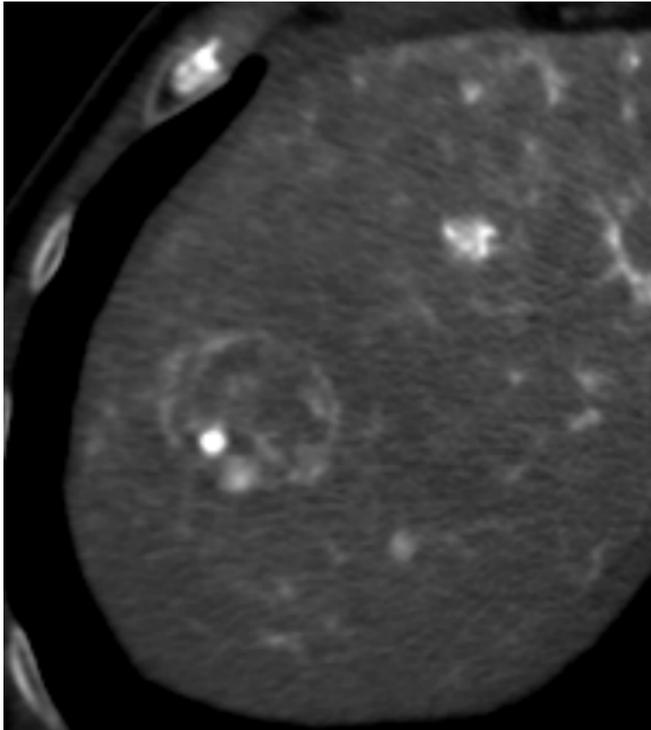

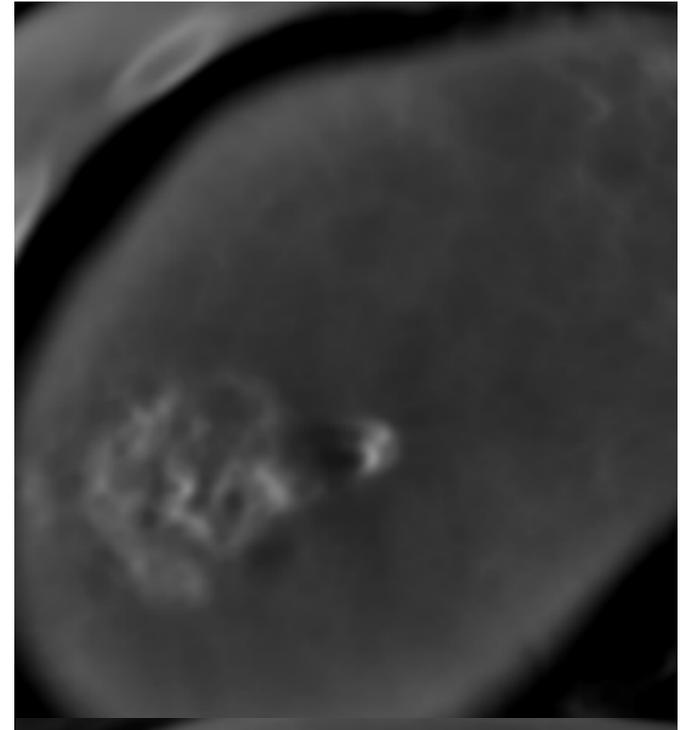

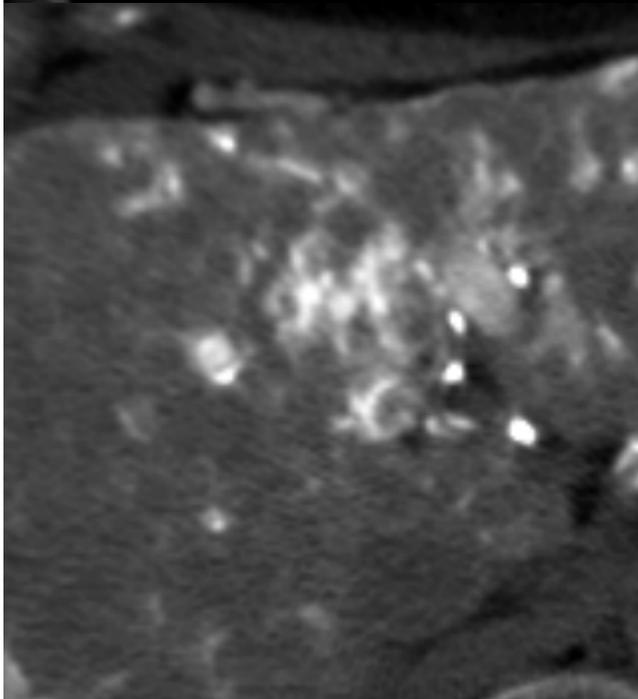

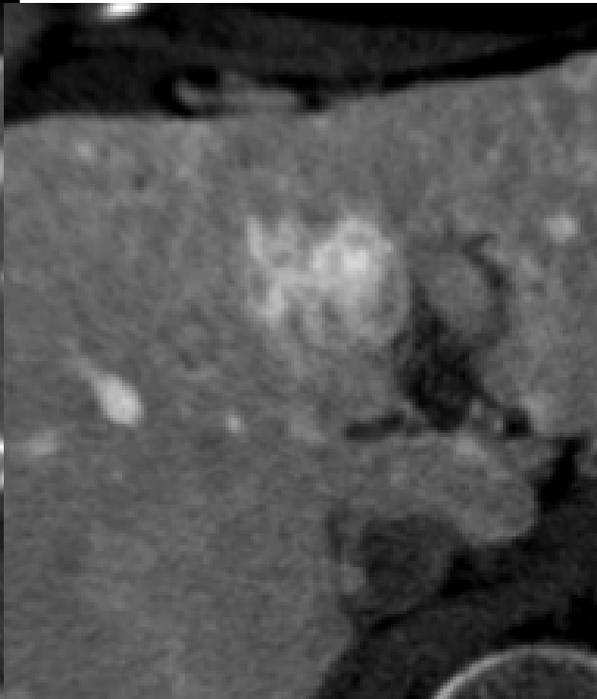

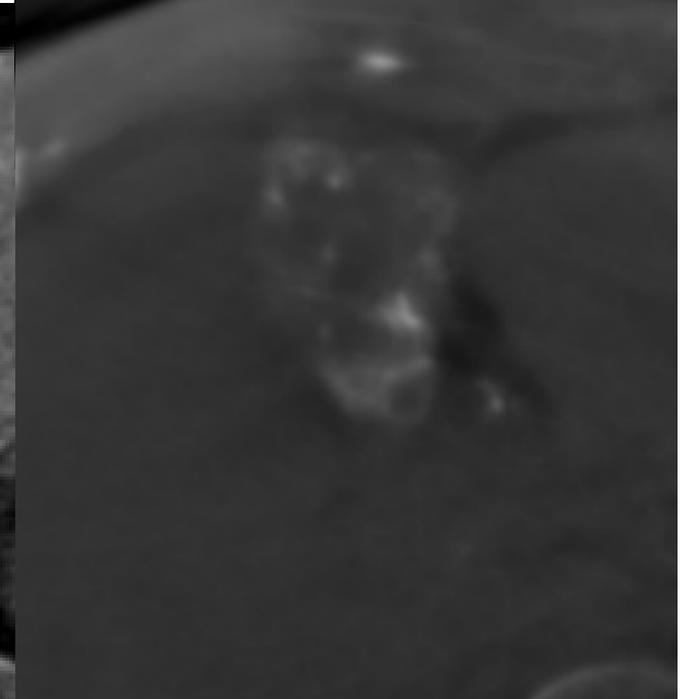

2011/05/11

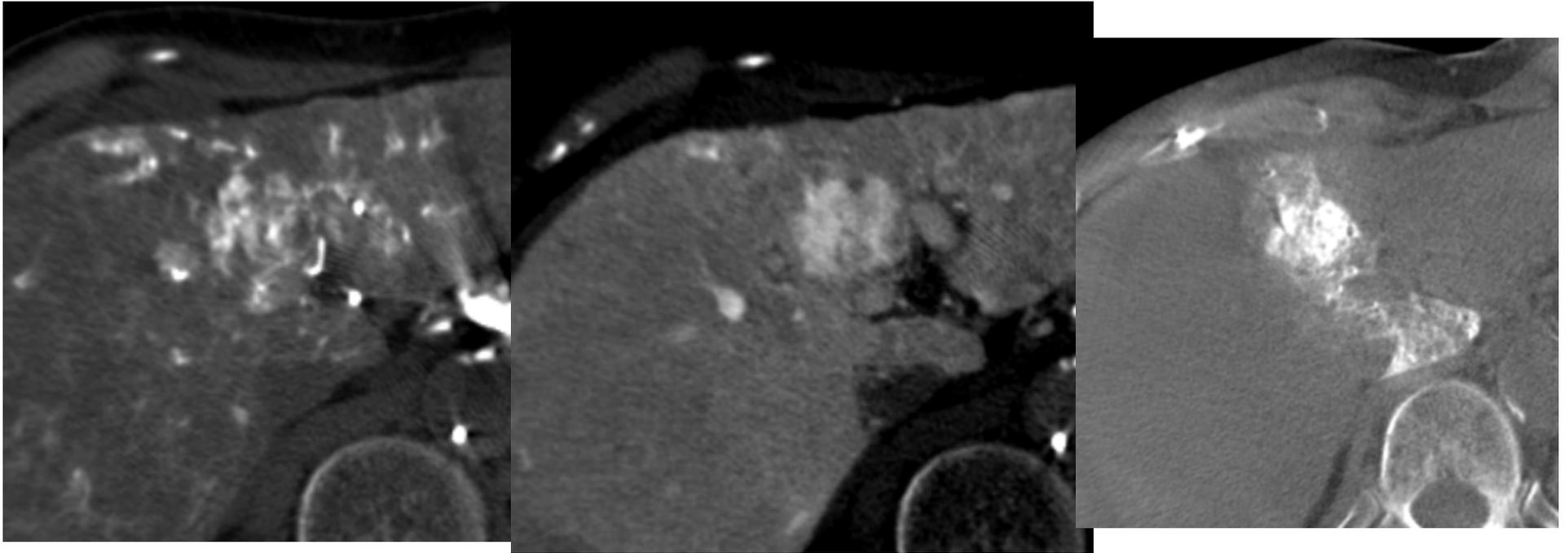

2011/06/21

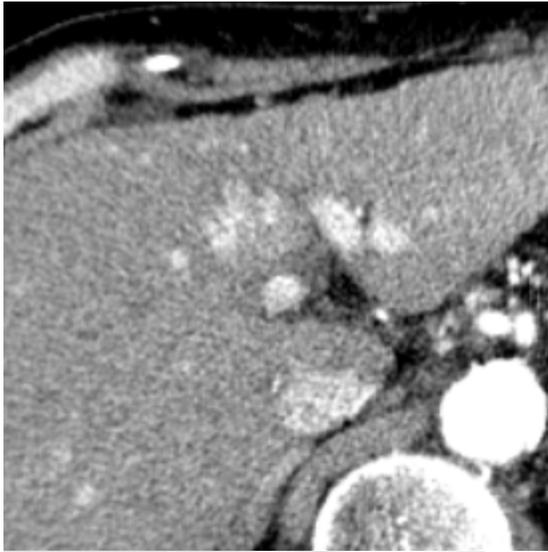

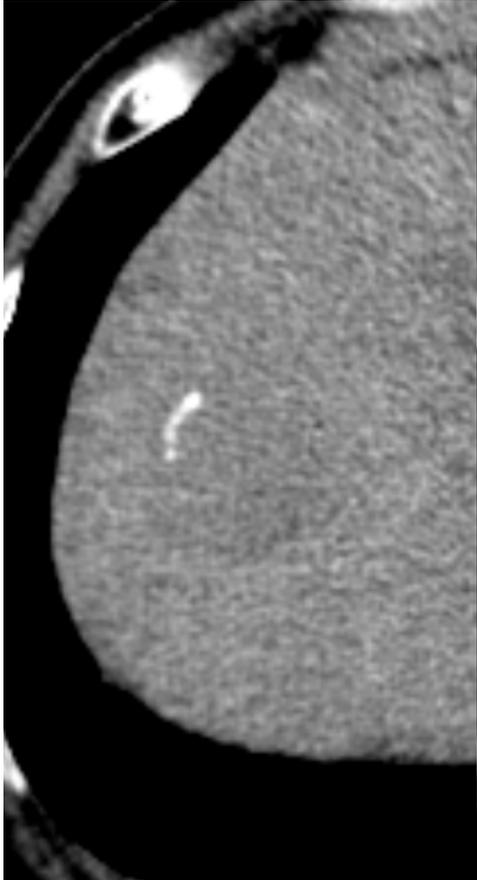

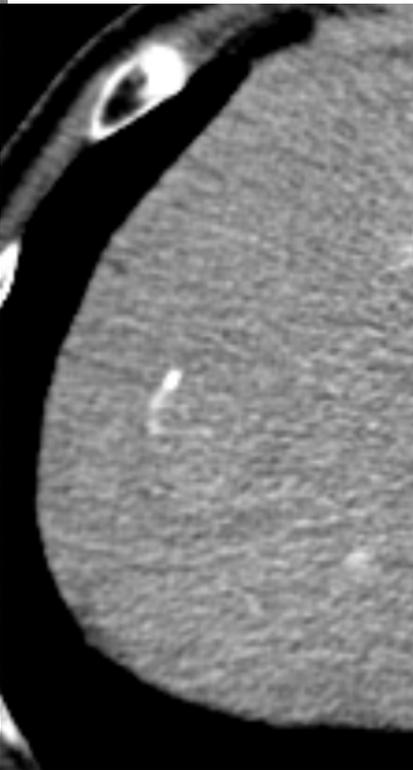

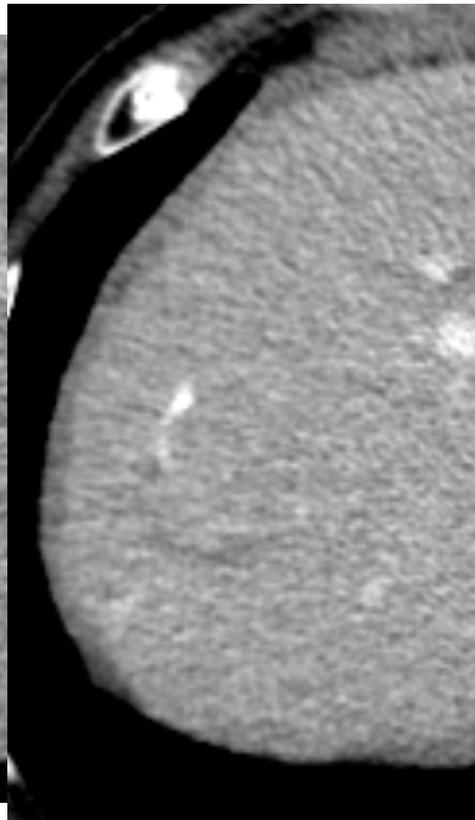

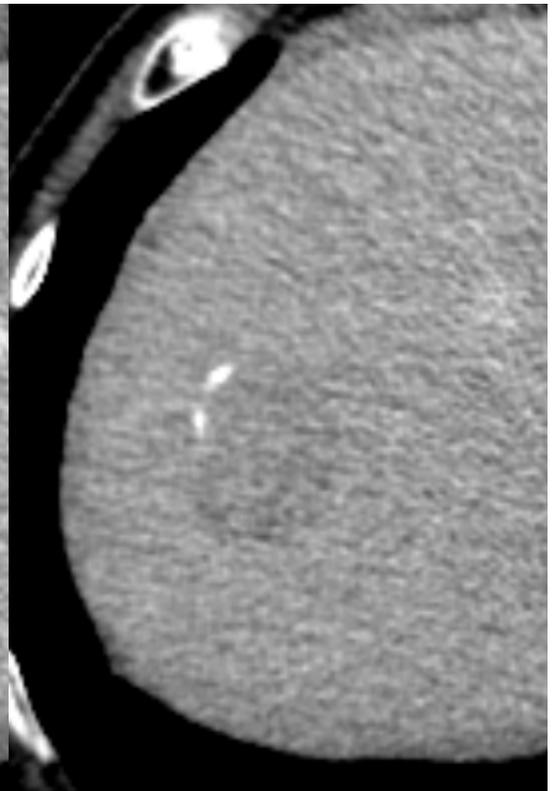

2011/07/13

腹水大量でTAE・RFA中止

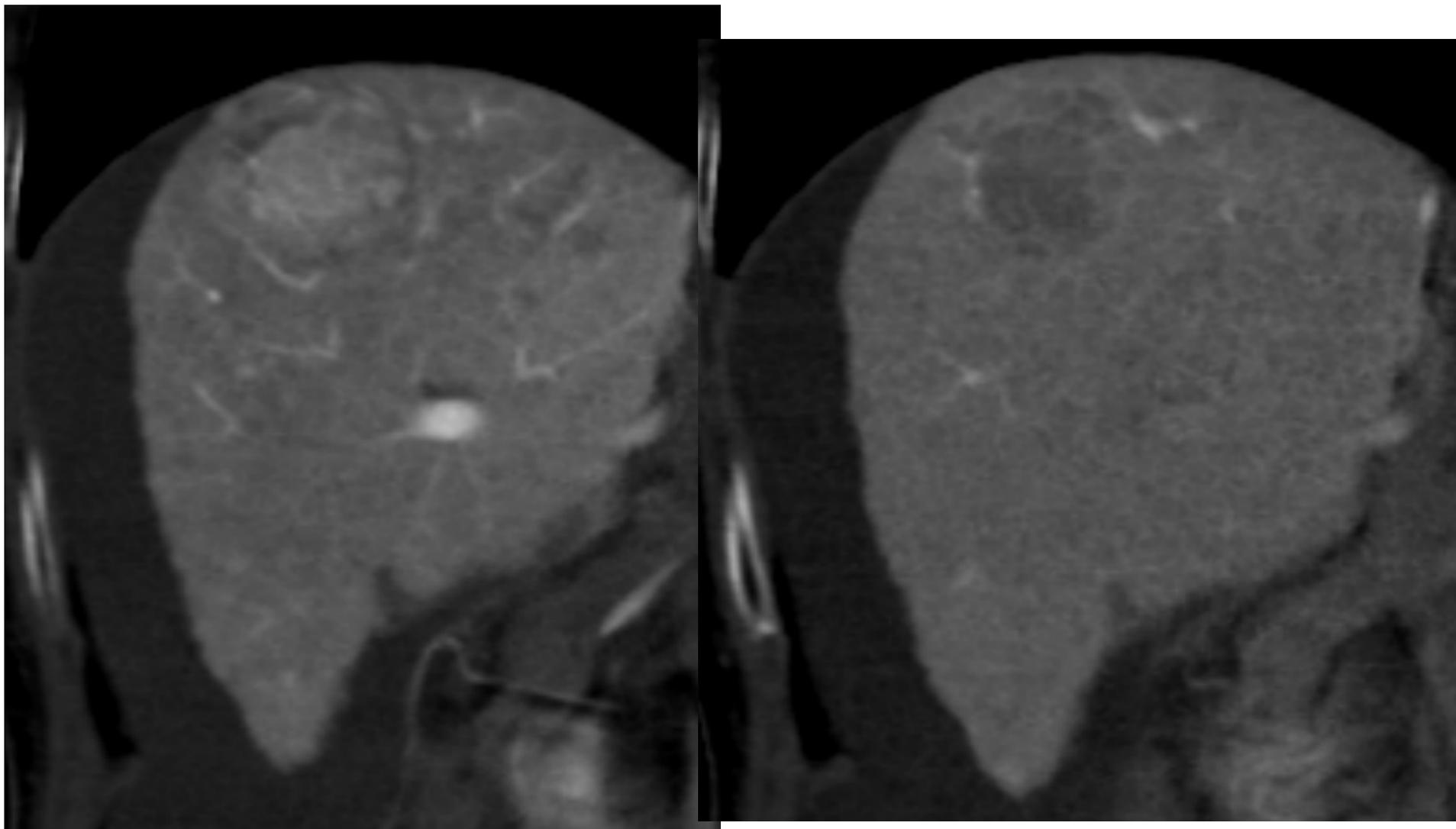

2011/07/20  
RFA



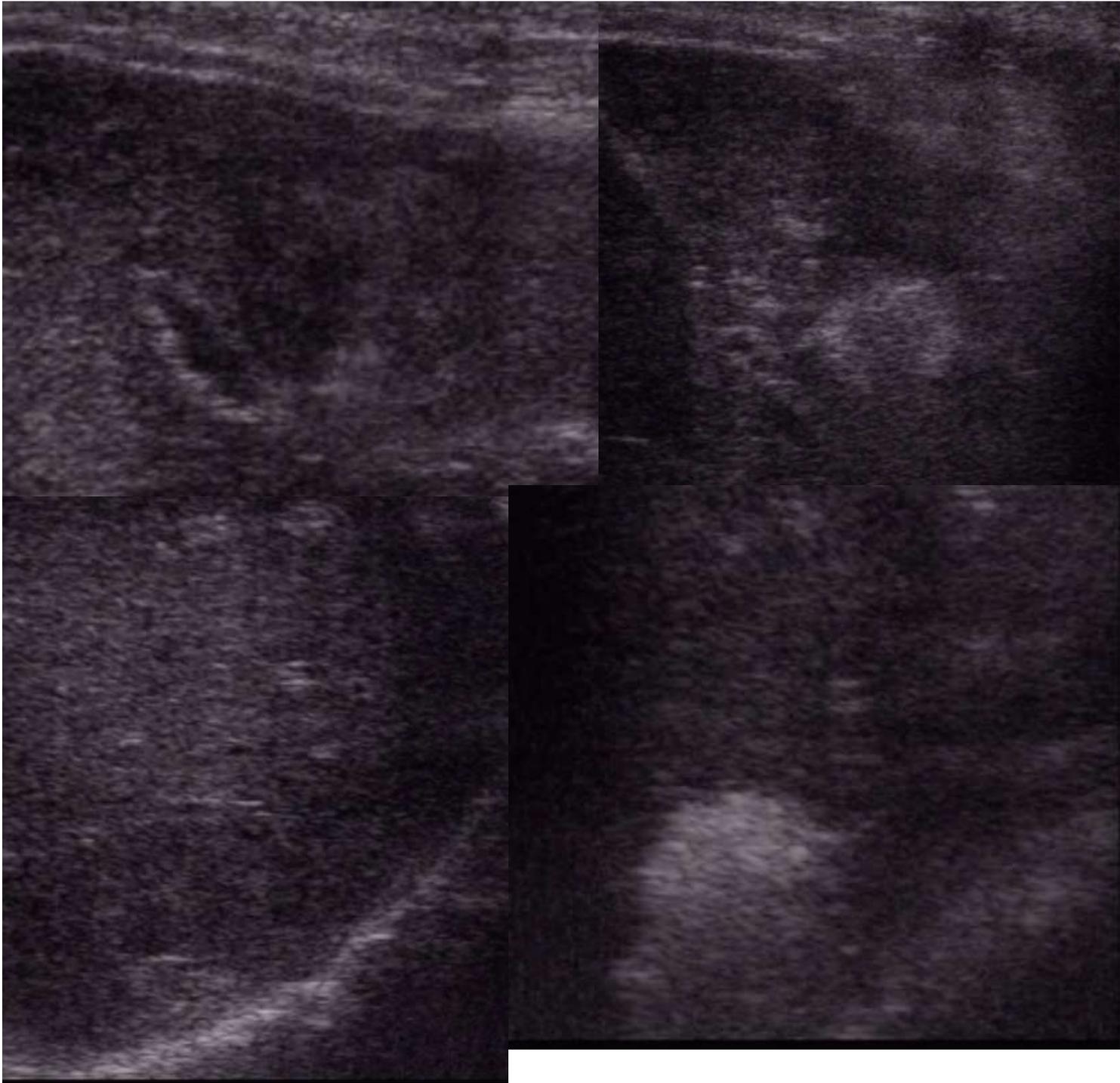

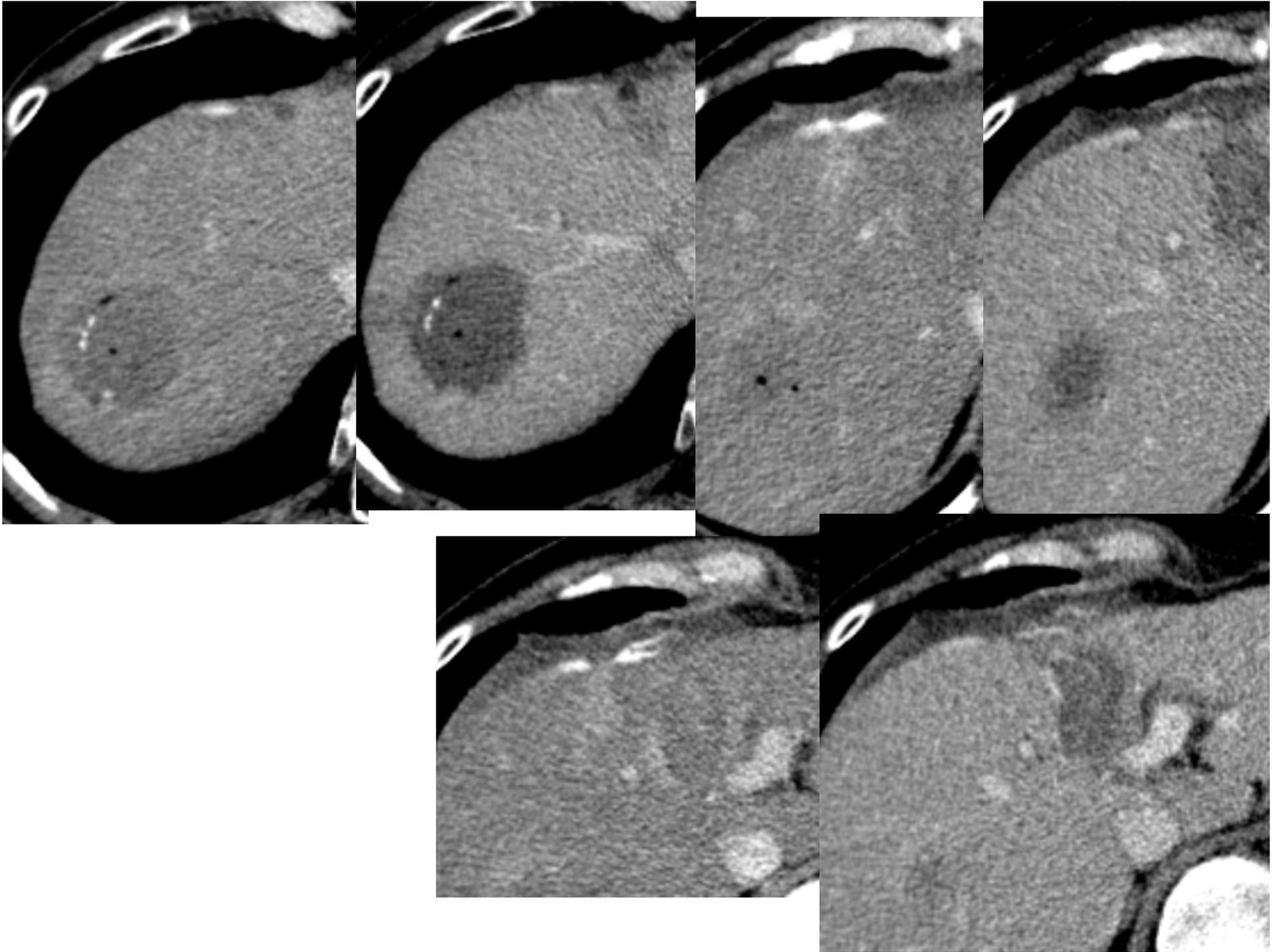

2011/07/21





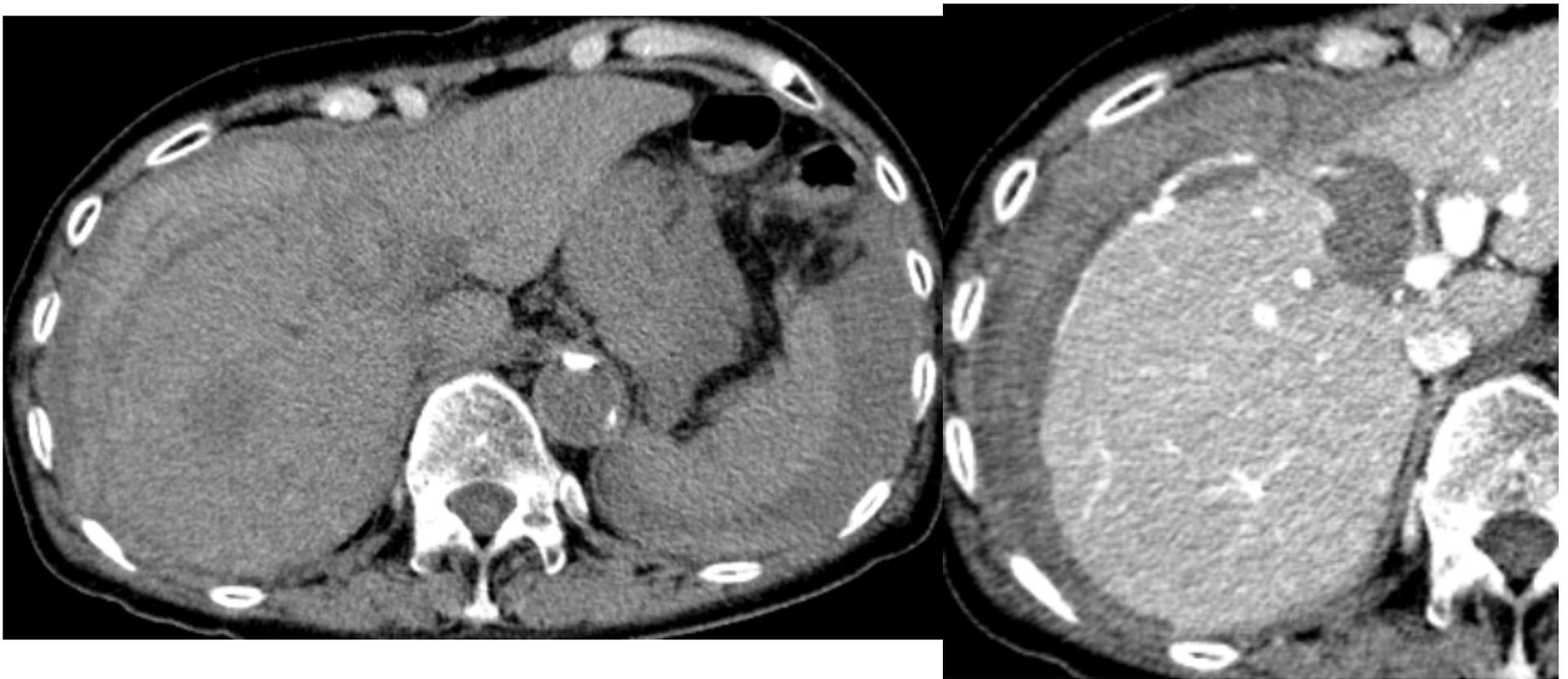

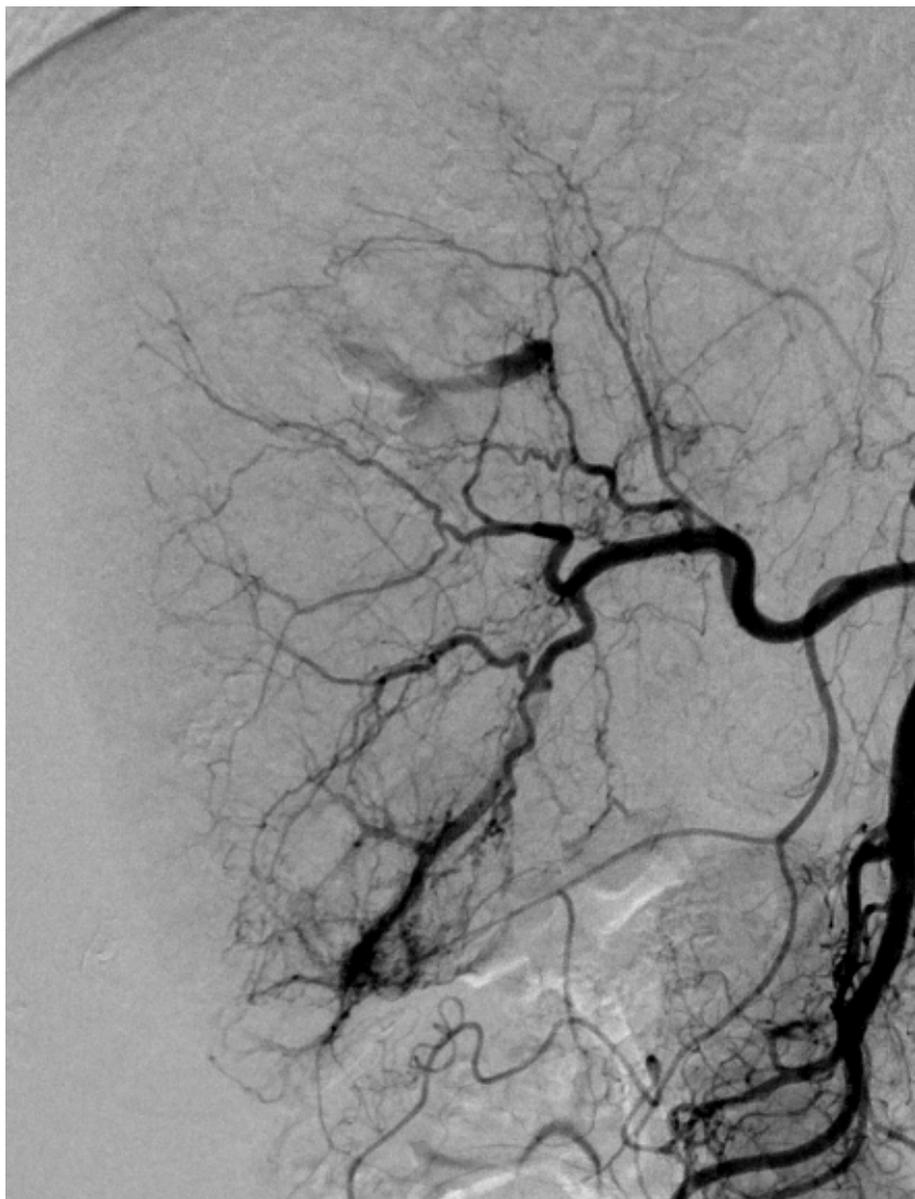

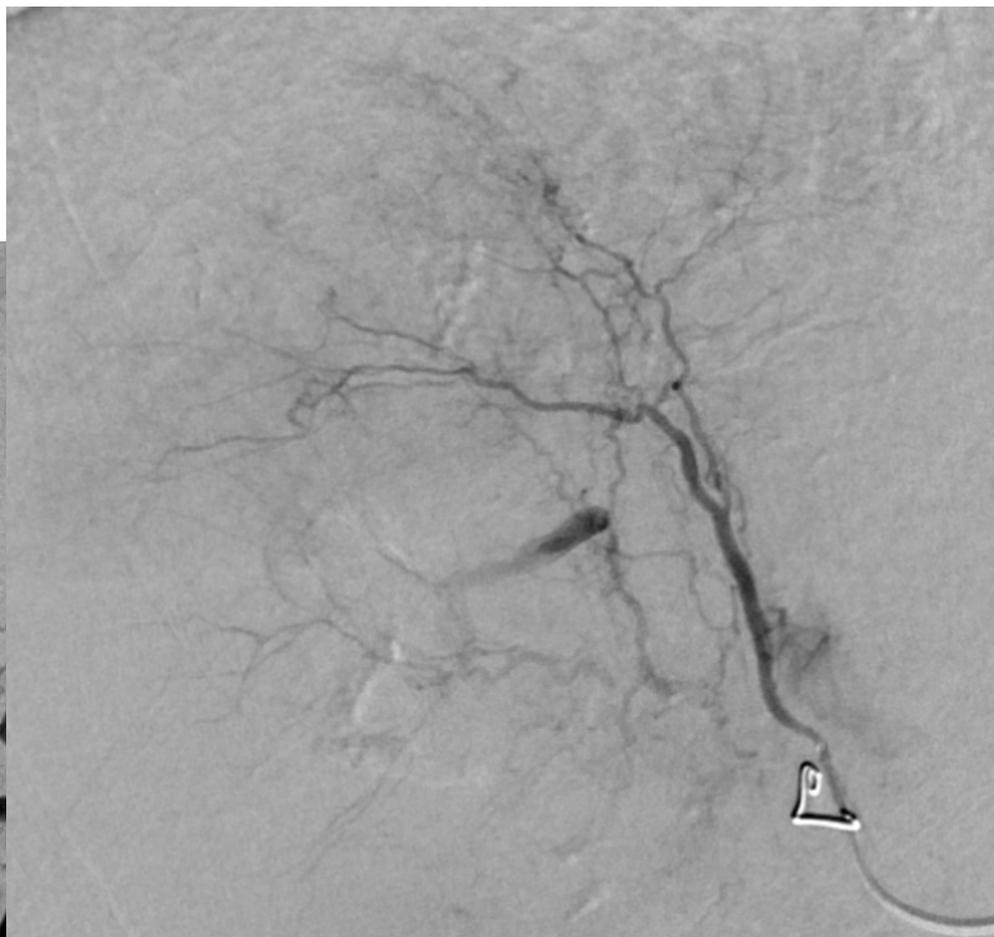

- 中肝動脈末梢から造影剤血管外漏出所見
- 中肝動脈を選択時、内膜剥離、
- 塞栓術が不可能に。
- 起始部を2mm\*3mmボルテックスコイルにて塞栓
- 最終的には中肝動脈全てが見えない状態
- 血圧80mmHgが100~110mmHgに上昇
- 血小板 4.8万



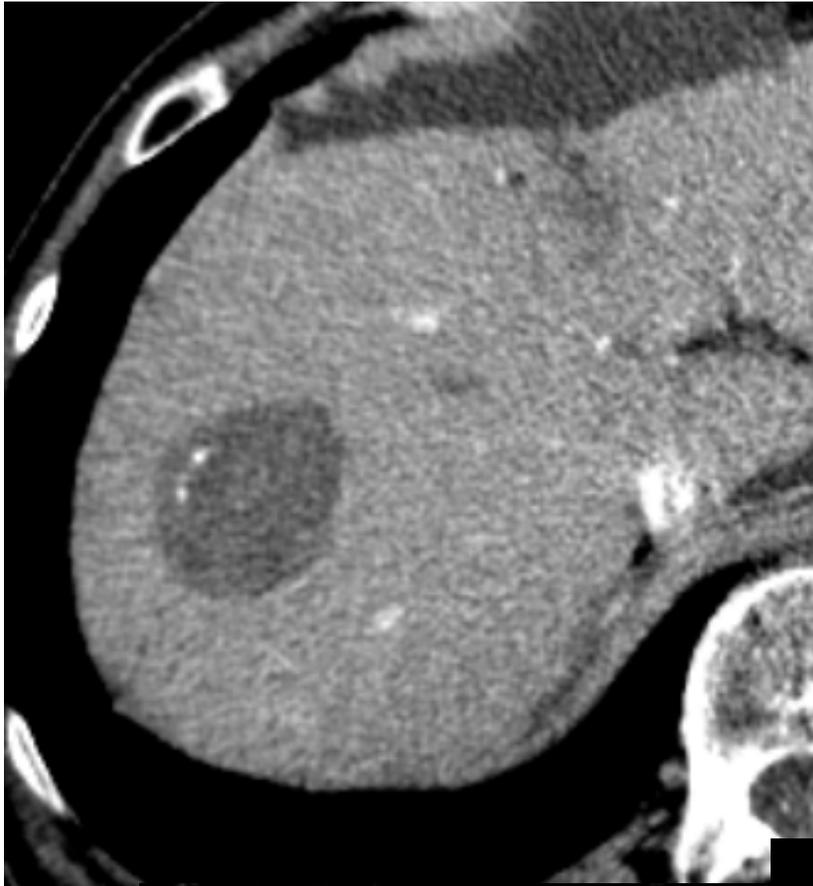

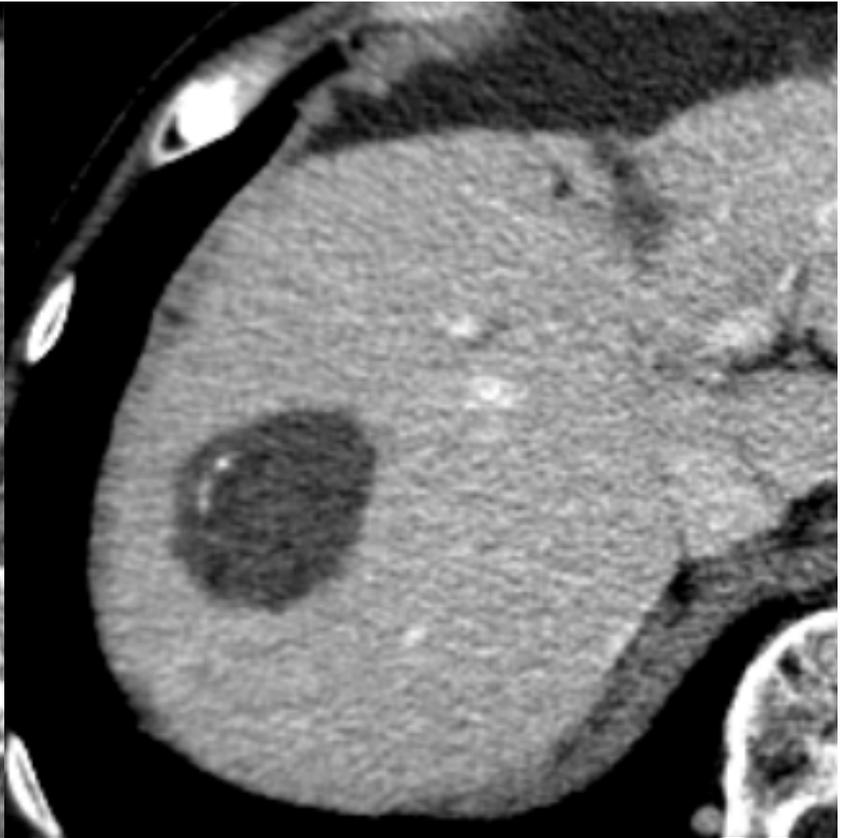

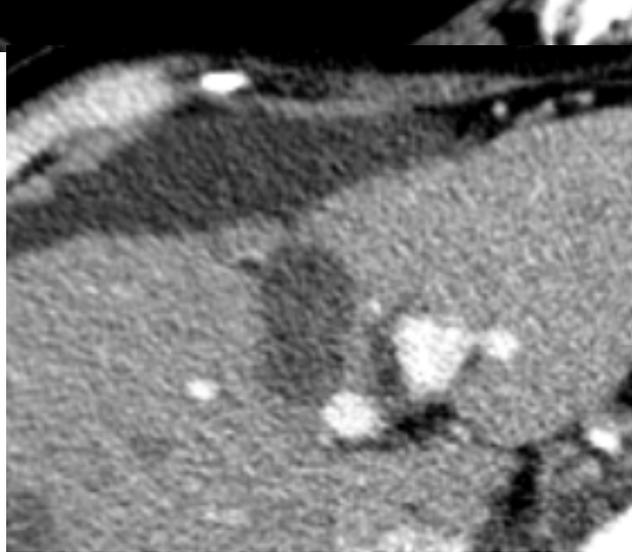

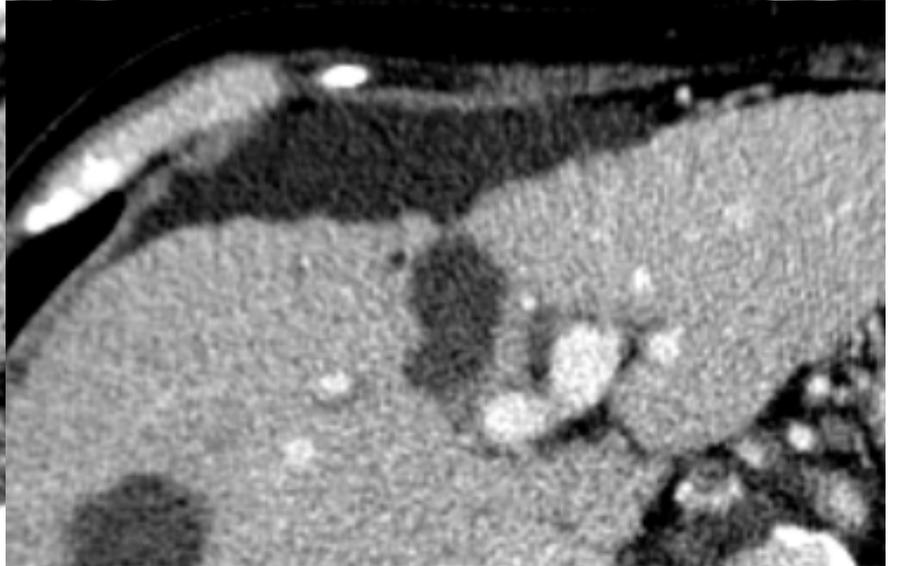

2011/09/15

- 出血2/126RFA
- TAEにて止血  
(PVA,microcoil)
- 63/4133 1.5%
- 2 dead
- 血小板 OR 0.88/1万
- 大きさ OR 1.06/1mm
- Eur. J. Radiolo 2007
- J Clin. Gastroenterol  
2010